

FIGURE 1



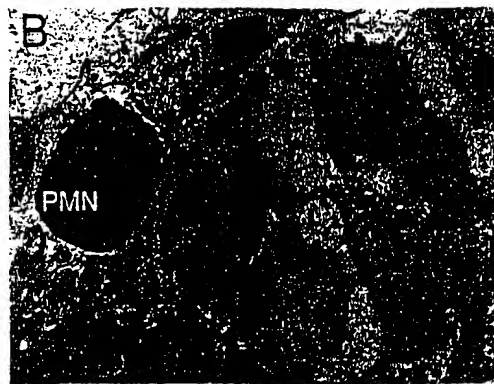

FIGURE 2

OIPF JO/144
NOV 07 2002
PATENT & TRADEMARK OFFICE

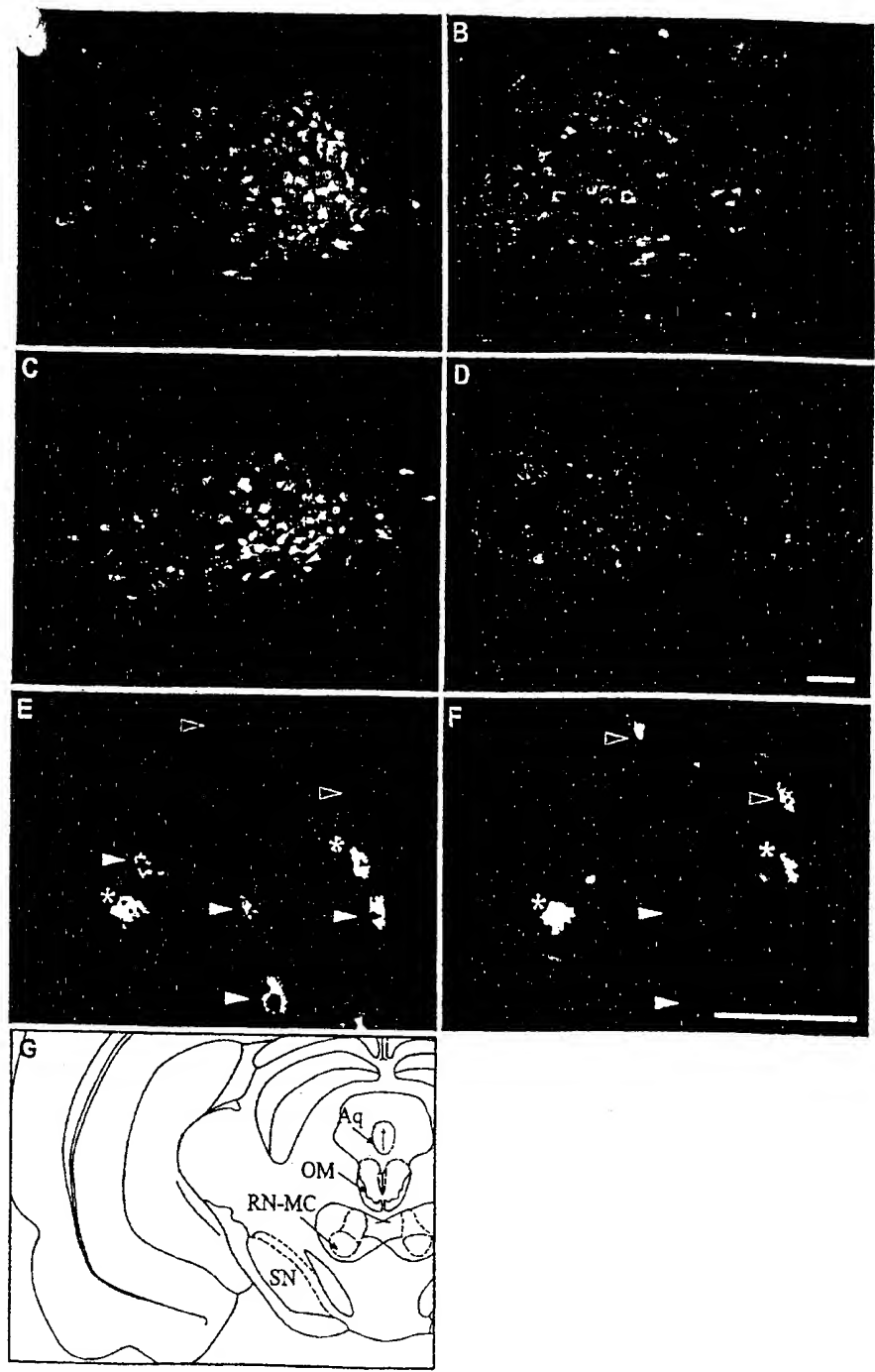

Figure 3

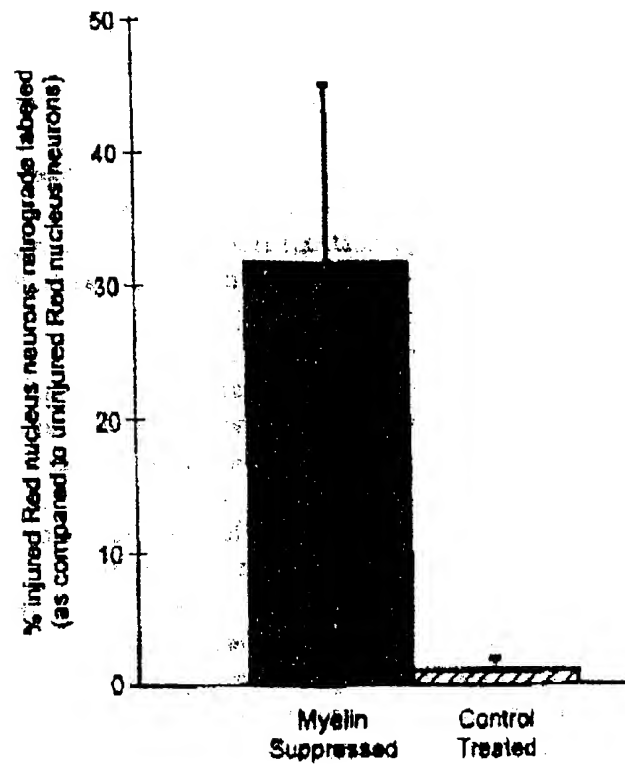

FIGURE 4

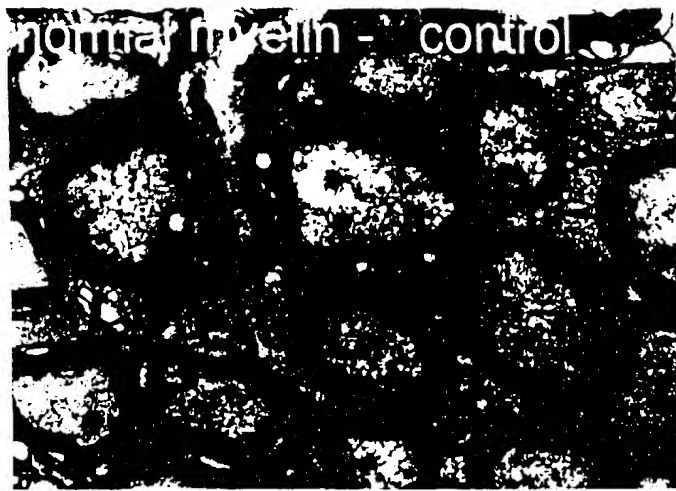

FIGURE 5

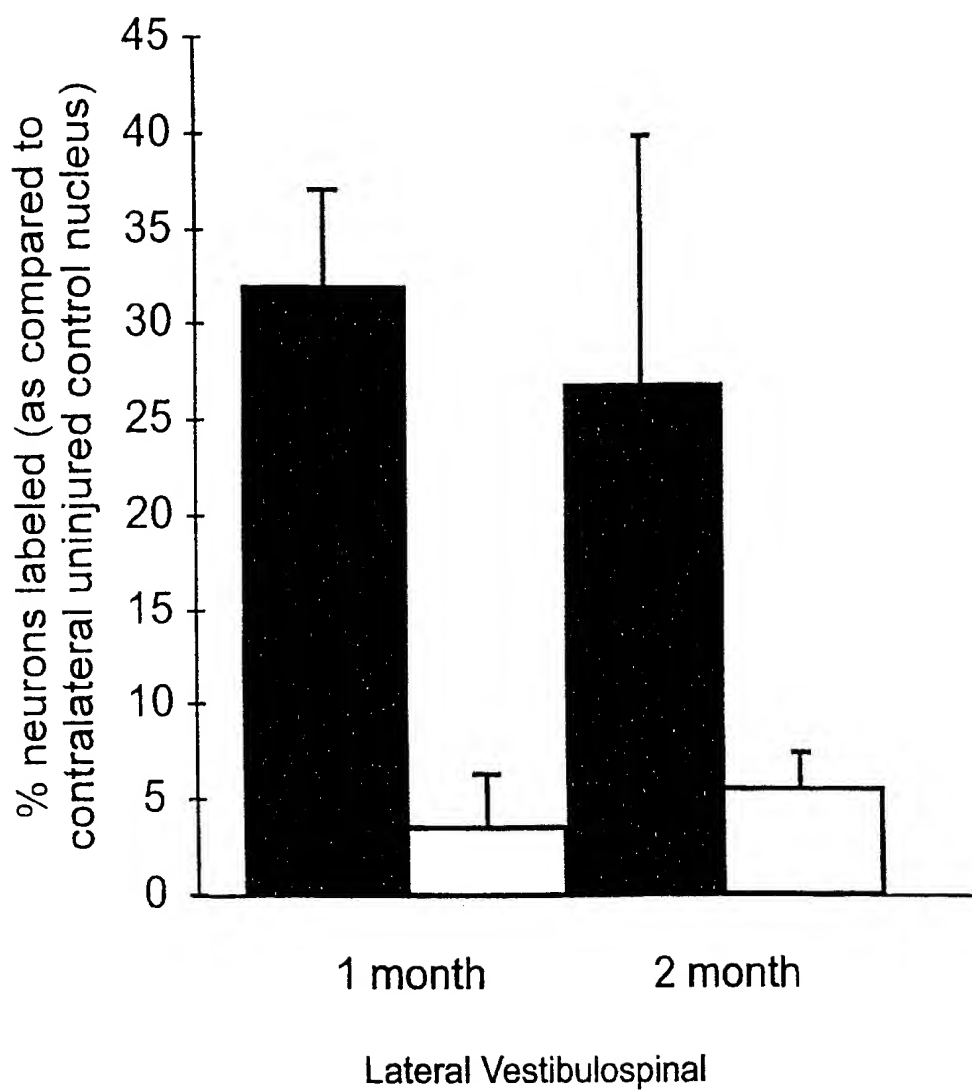

FIGURE 6

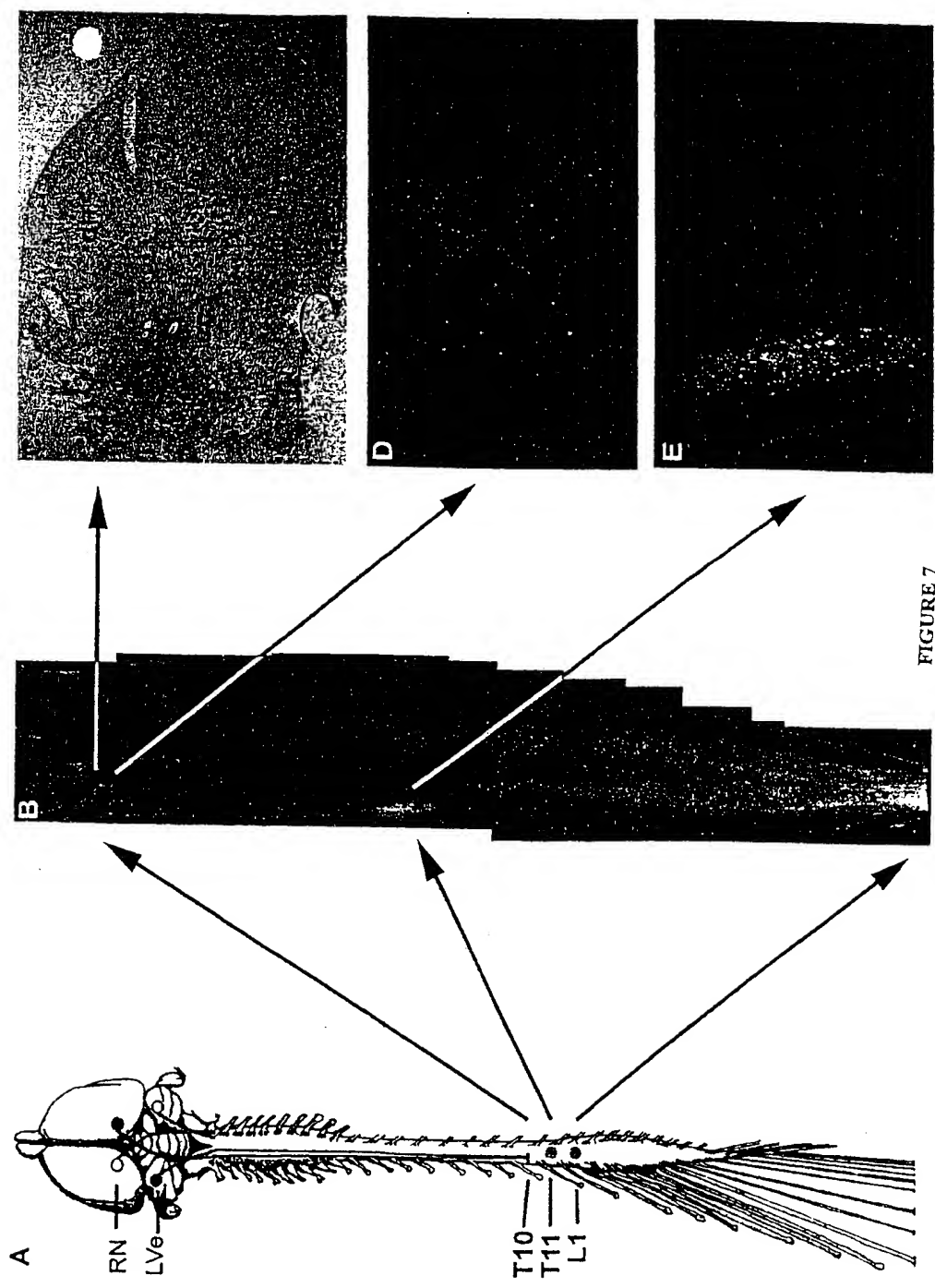

FIGURE 7

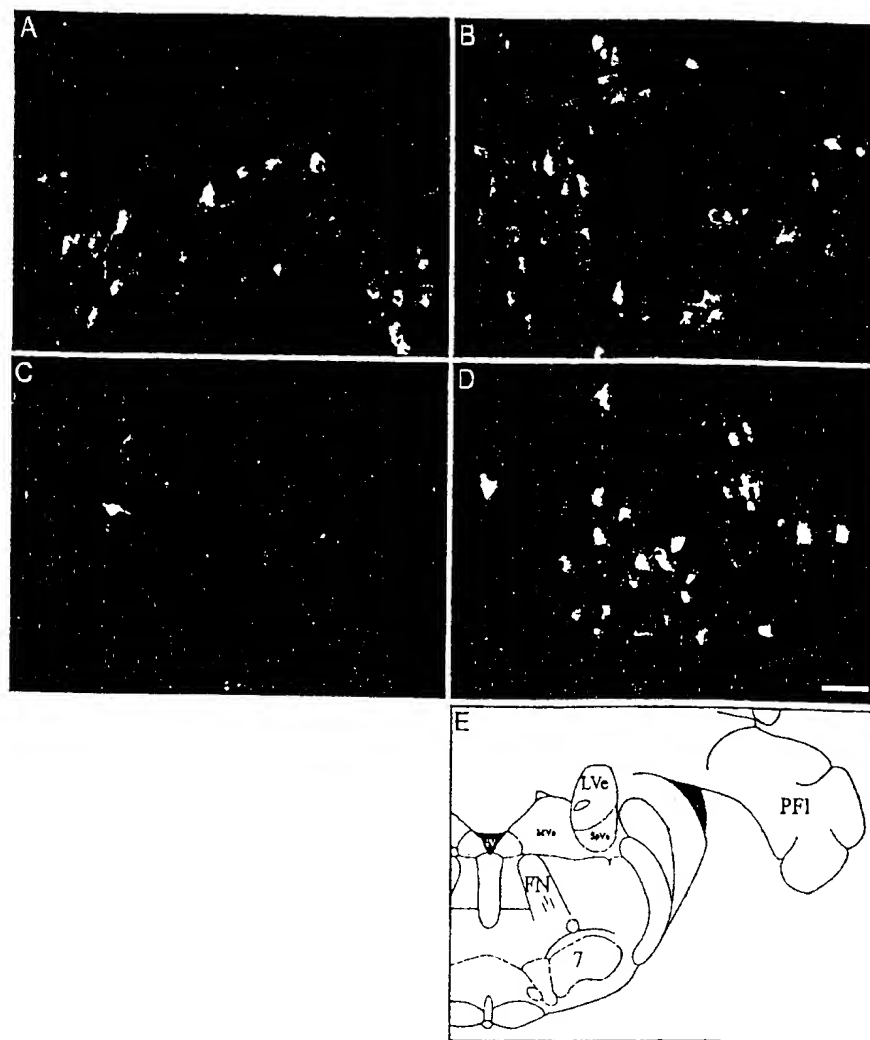

Figure 8

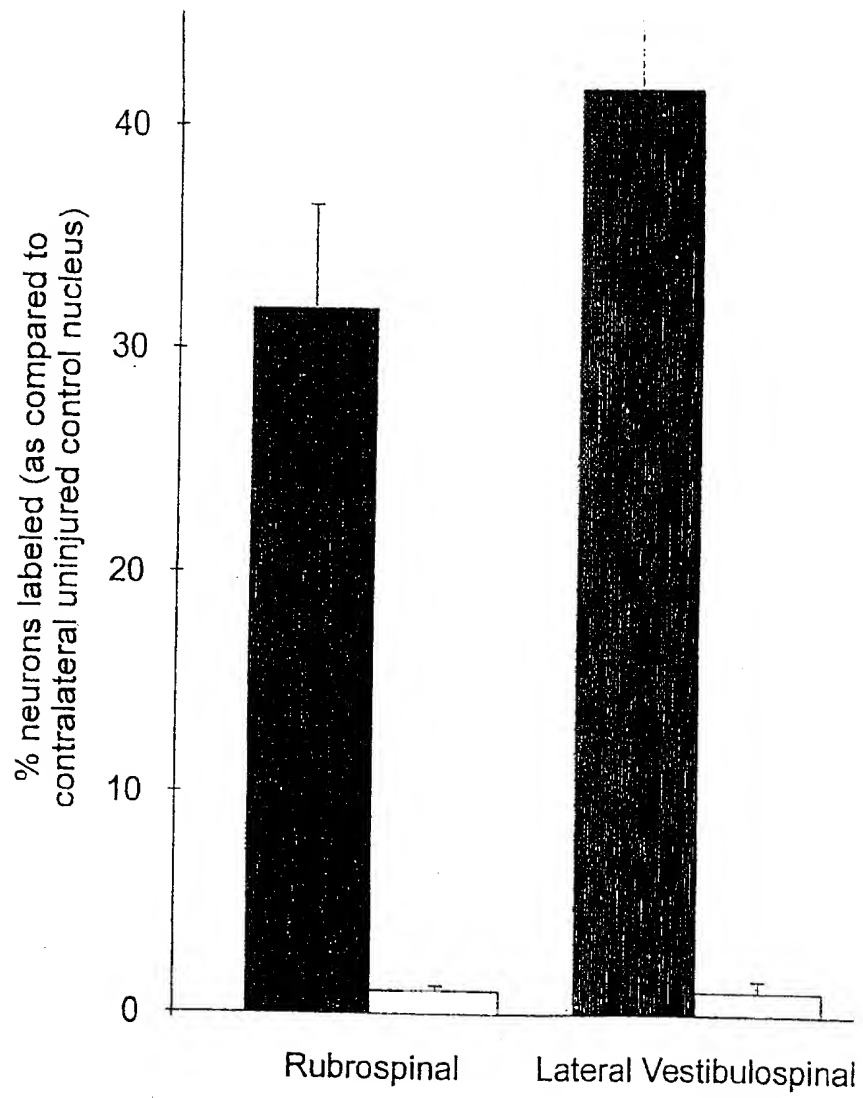

Figure 9

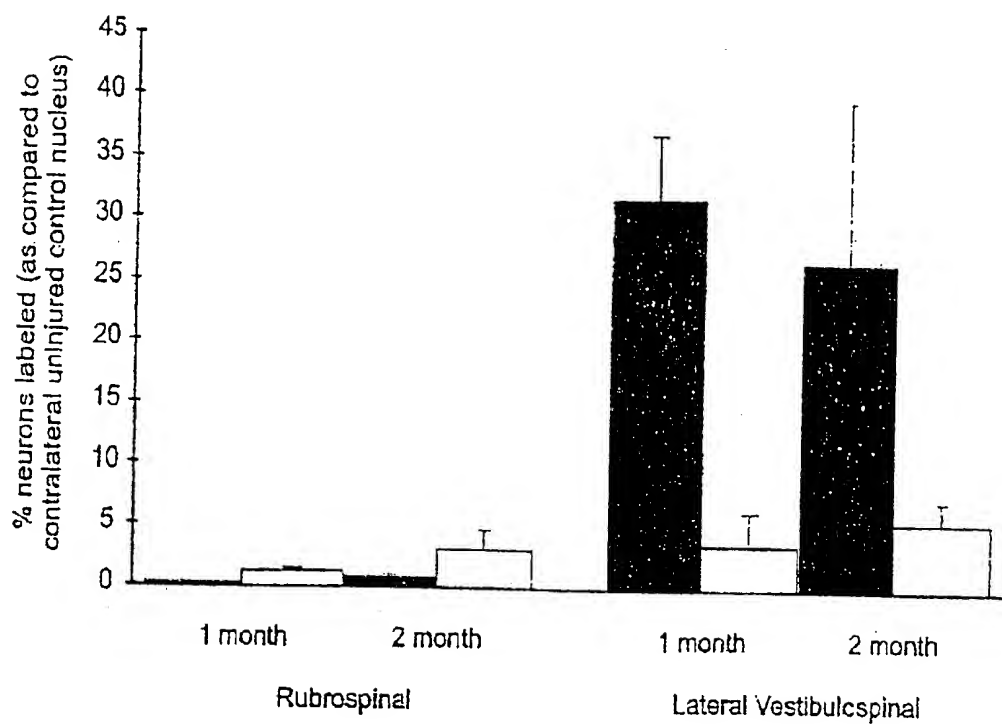

FIGURE 10